Disc Disease

Different Types of Discs

Below are examples of different types of disc extrusions, herniations, and general disc disease imaging findings. The goal of this page is to demonstrate how different the imaging appearance can be in disc disease to help better identify pathology when it is encountered while scanning.

Acute Disc



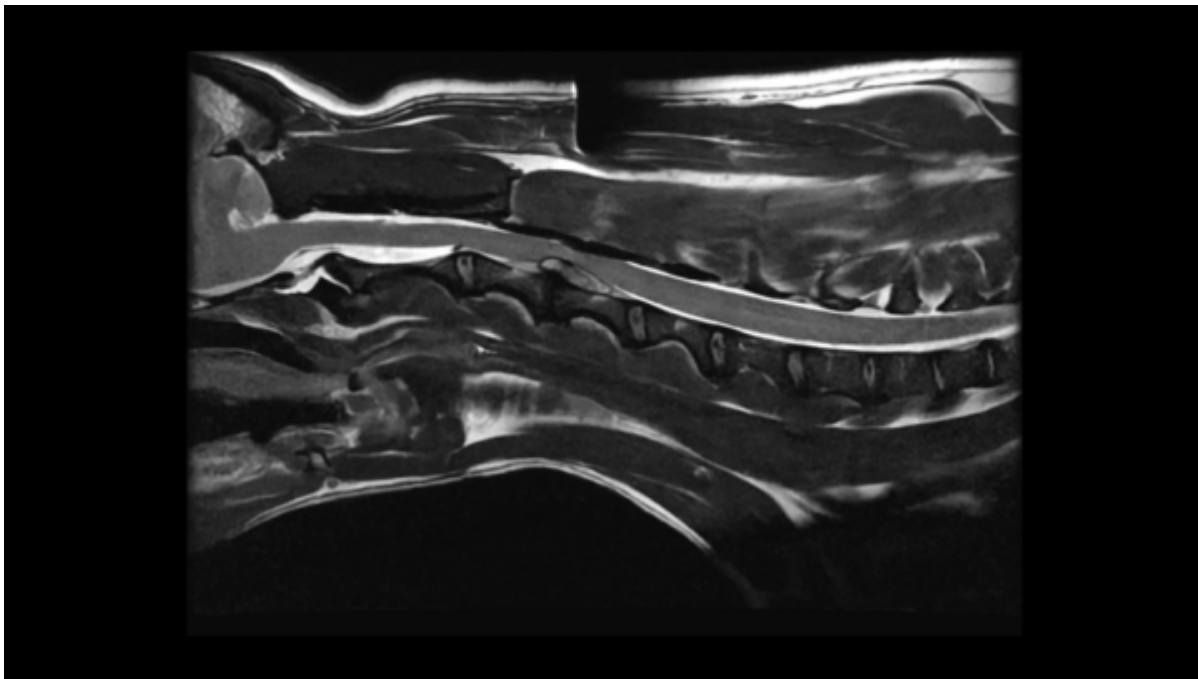

Chronic Disc



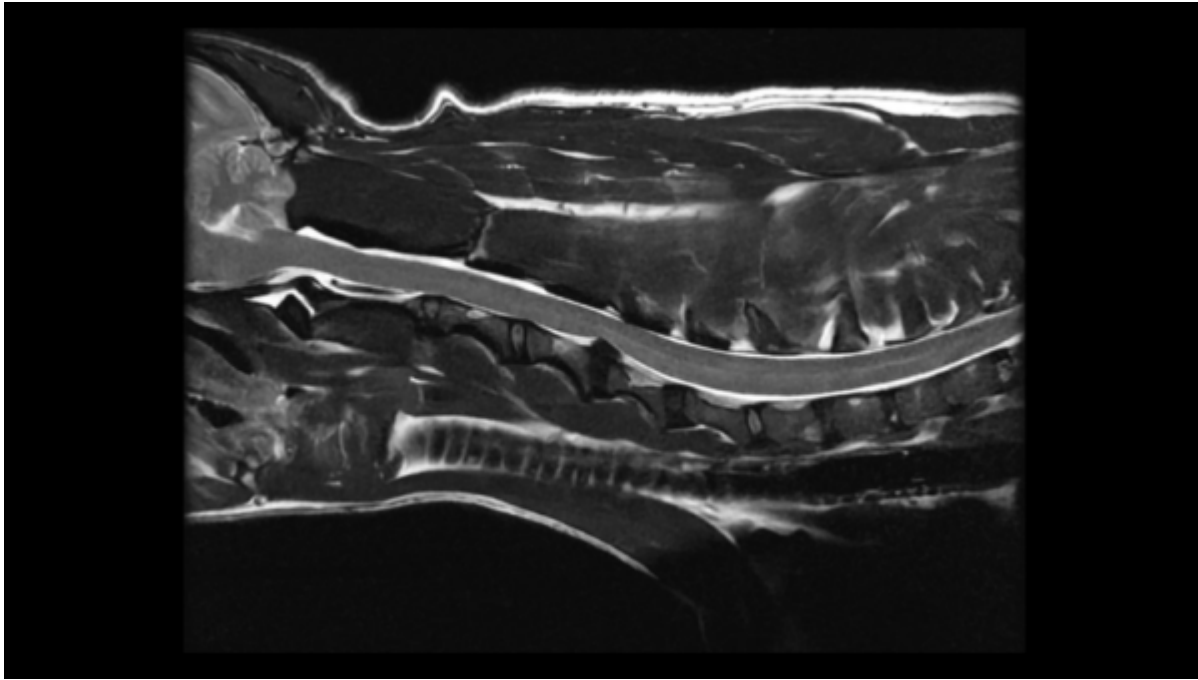

Disc Degeneration, no Herniation or Extrusion



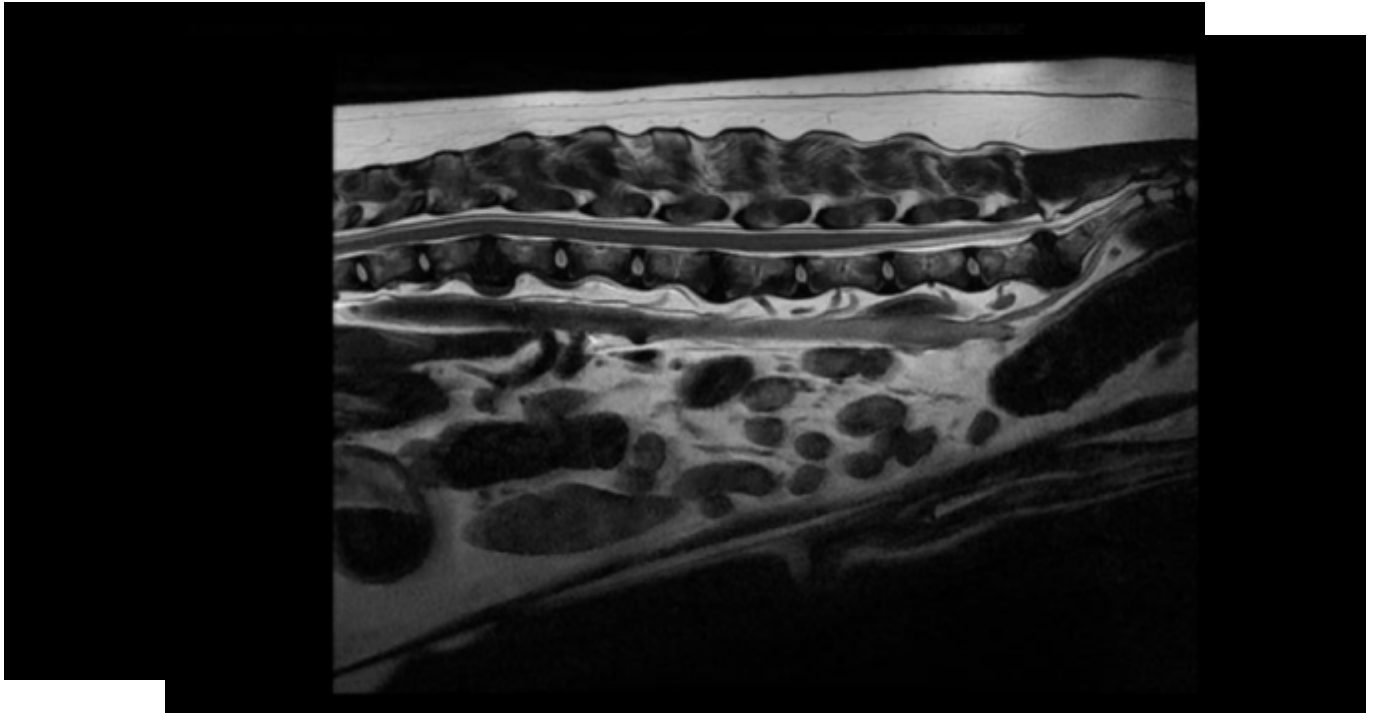

Right Sided, Large Extrusion



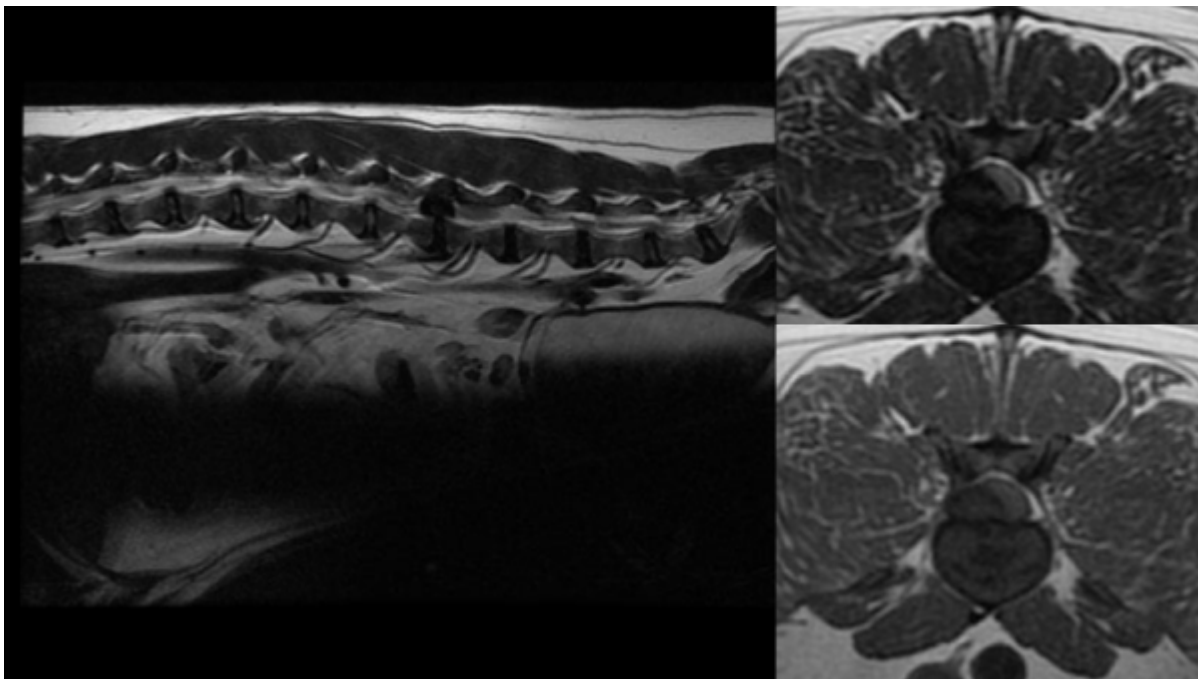

Foraminal Disc



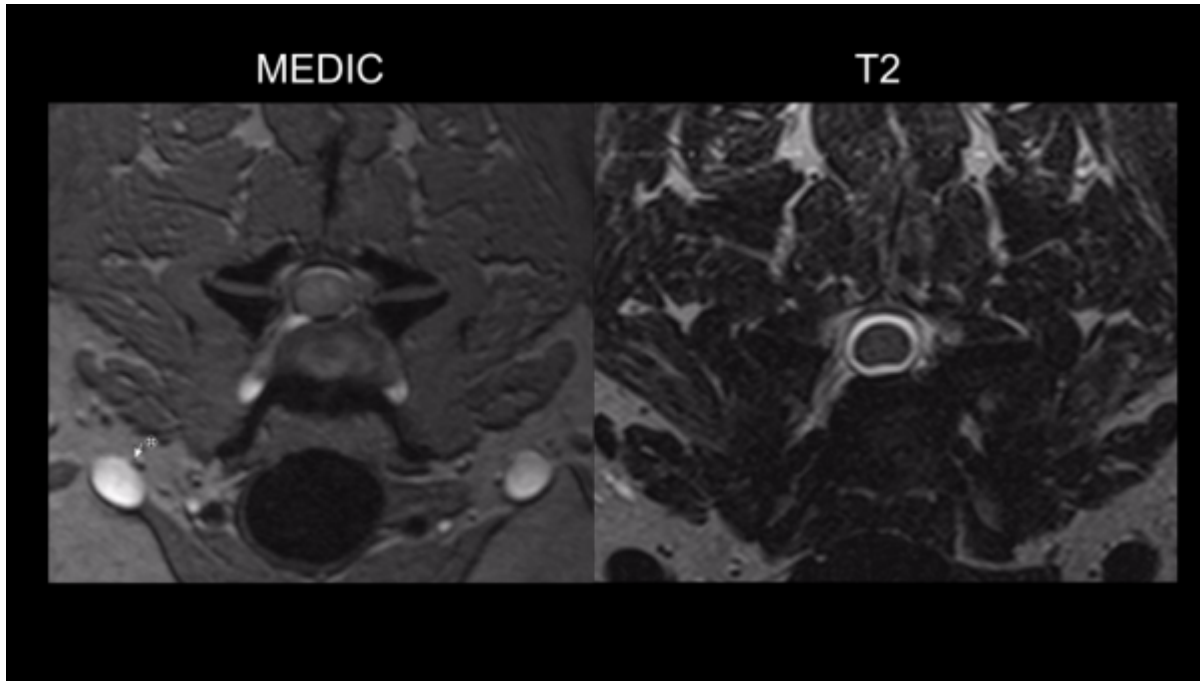

From:
<https://wiki.virtual-scan.com/> - **Veterinary MRI Wiki**

Permanent link:
https://wiki.virtual-scan.com/doku.php?id=library:disc_disease_profiles&rev=1742312137

Last update: **2025/03/18 15:35**

