Disc Disease

Disc Pathology

Below are examples of different types of disc extrusions, herniations, and general disc disease imaging findings. The goal of this page is to demonstrate how different the imaging appearance can be in disc disease to help better identify pathology when it is encountered while scanning.

Acute Disc

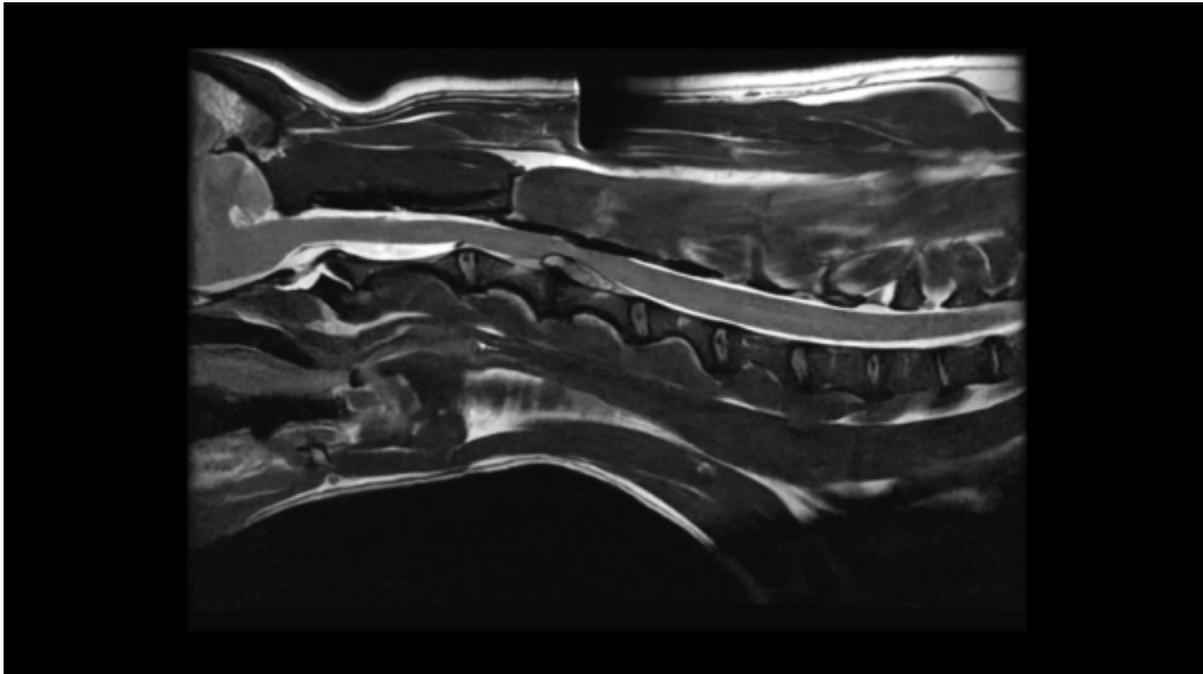

Chronic Disc

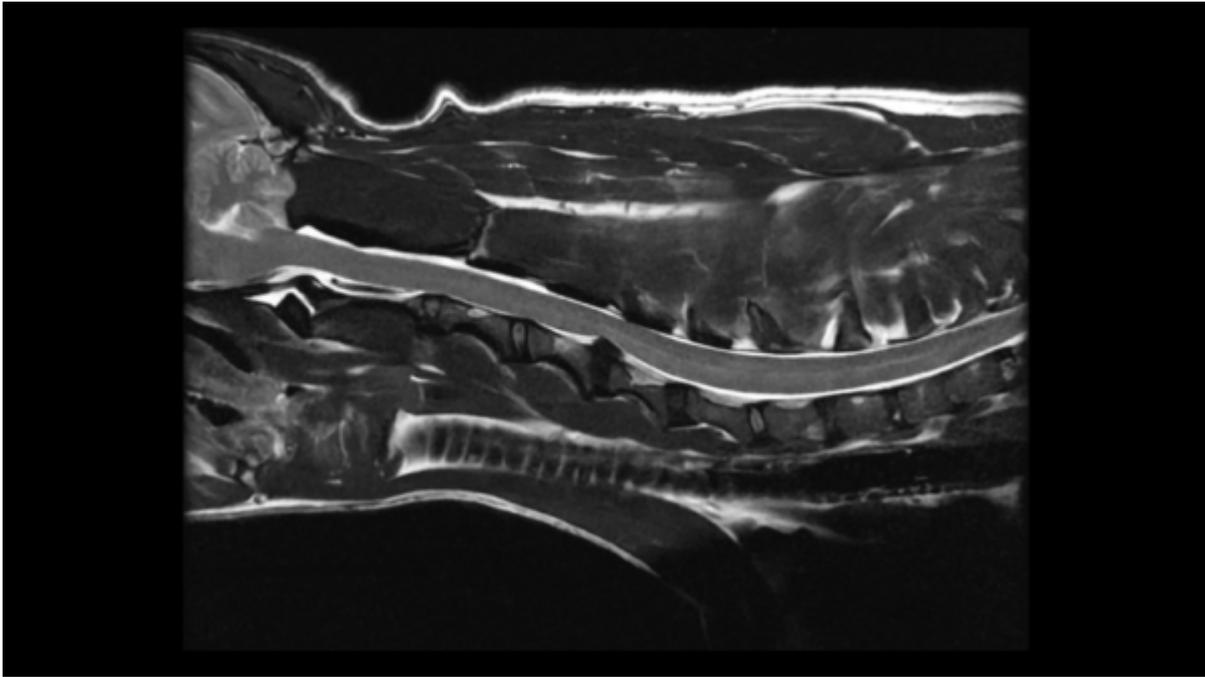

Disc Degeneration, no Herniation or Extrusion

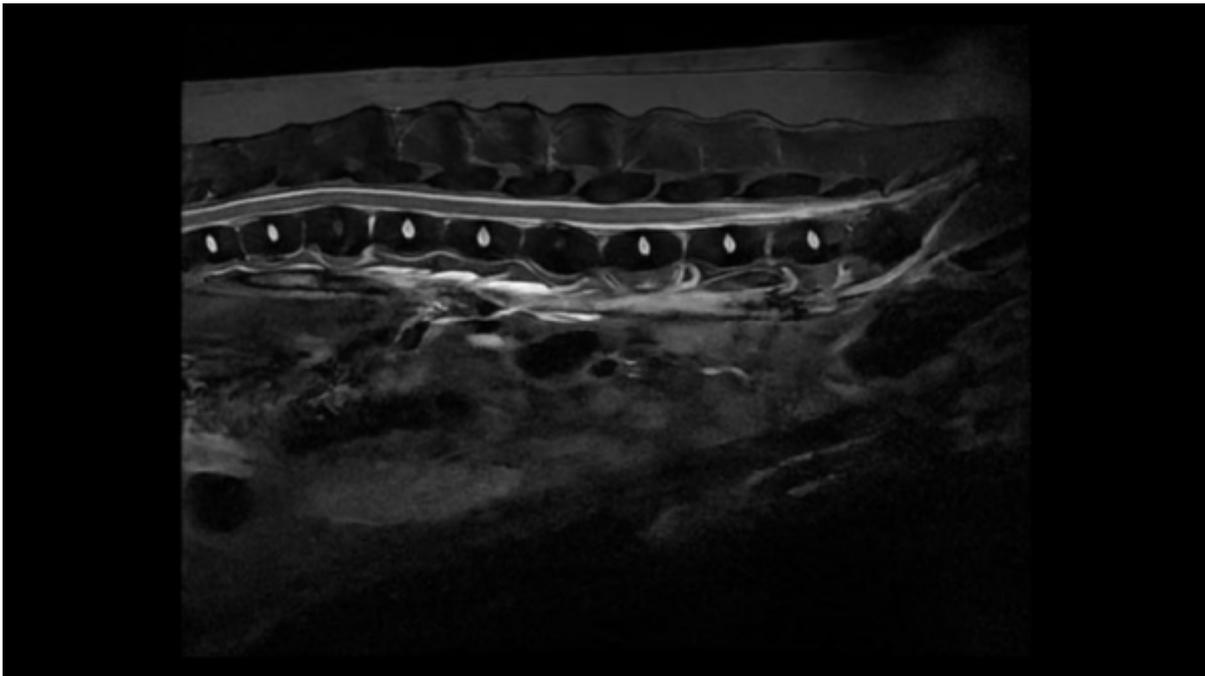

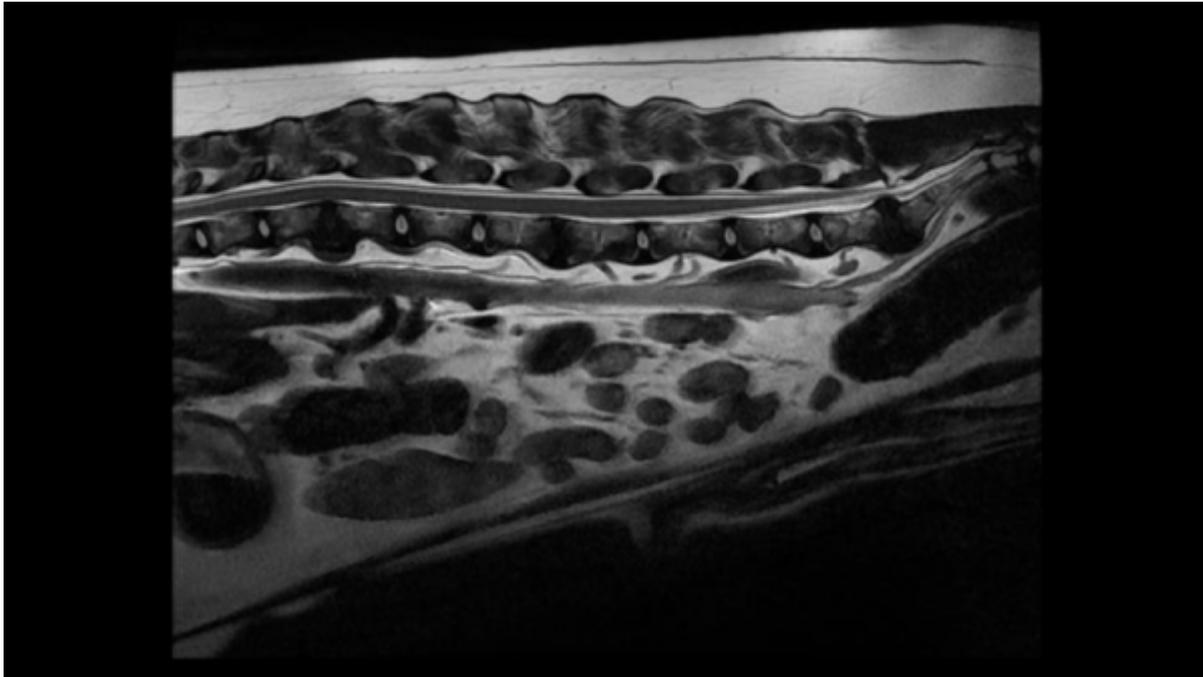

Right Sided, Large Extrusion



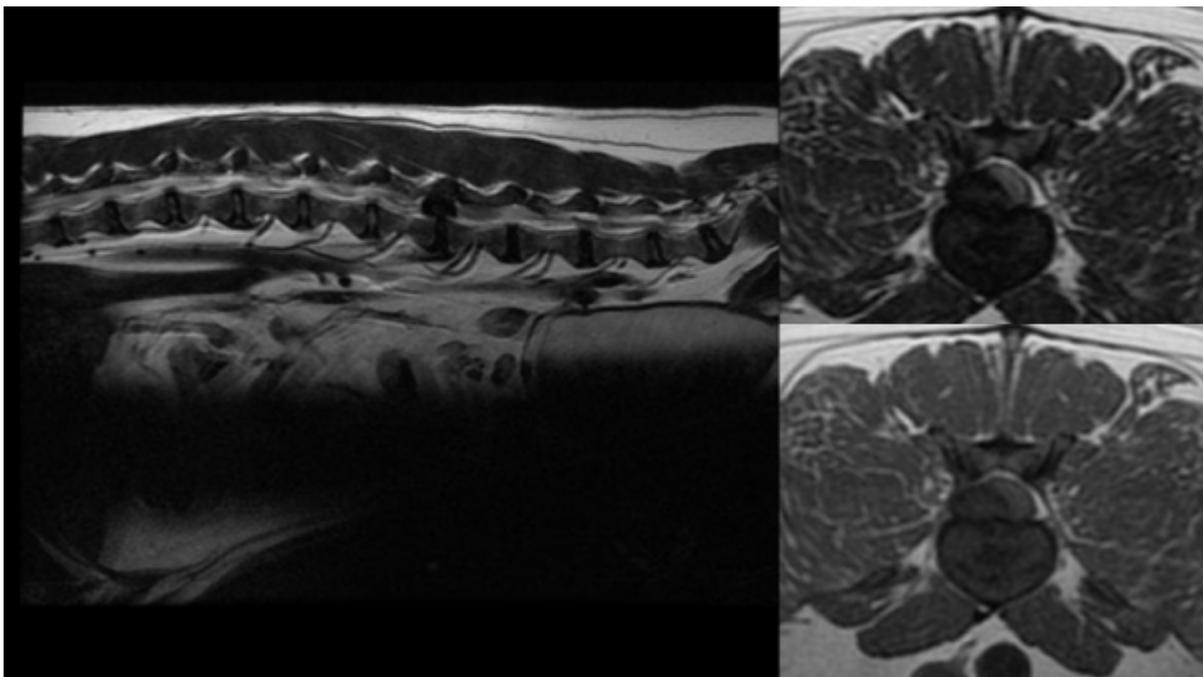

Foraminal Disc



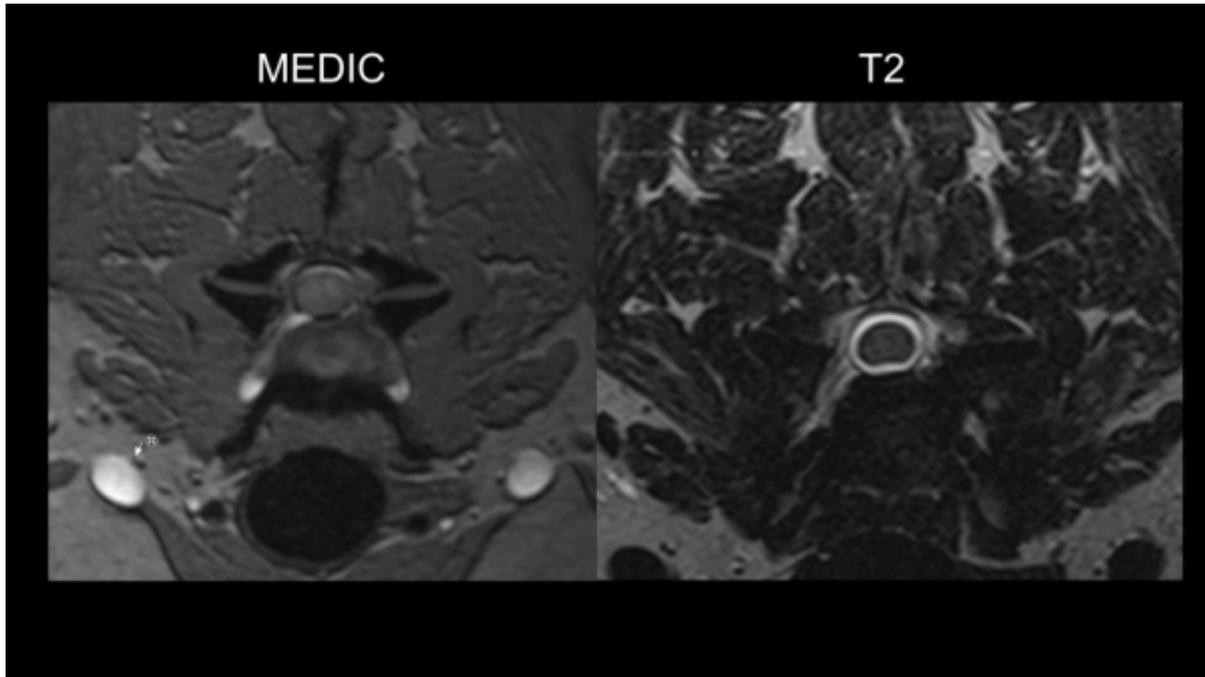

HNPE



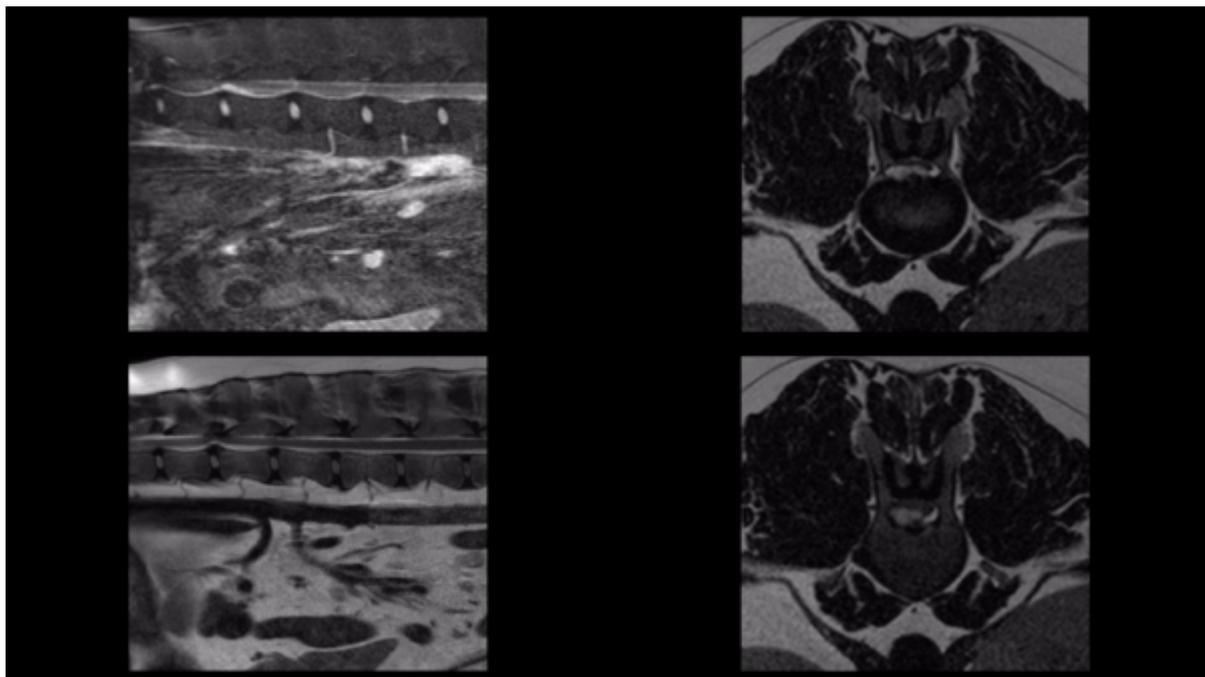

Hemorrhage



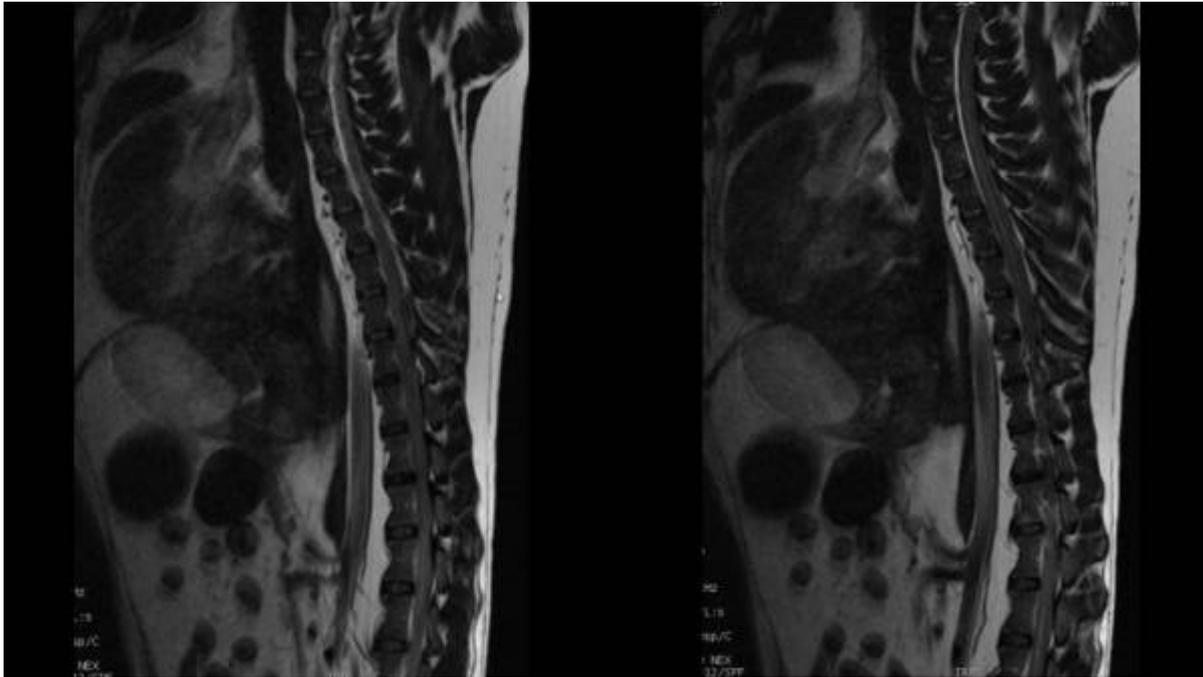

From:
<https://wiki.virtual-scan.com/> - Knowledge Portal

Permanent link:
https://wiki.virtual-scan.com/doku.php?id=library:disc_disease_profiles&rev=1750089488

Last update: **2025/06/16 15:58**

