

Other Spine Diseases

More Than IVDD

There is more to spine pathology than just IVDD! On this page, there will be case examples of non-IVDD pathology in the spine, and a list of any useful sequences.

Discospondylitis

Discospondylitis is an infection of the vertebral endplates and intervertebral disc, most commonly of bacterial origin. Some notable features are:

- Collapse of the IVD
- STIR/T2 hyperintensity
- Contrast enhancement
- Paravertebral inflammation or fluid like collections
- sclerotic changes to vertebrae

Useful sequences:

- STIR
- T1 with and without fat saturation
- T1 post contrast with fat saturation



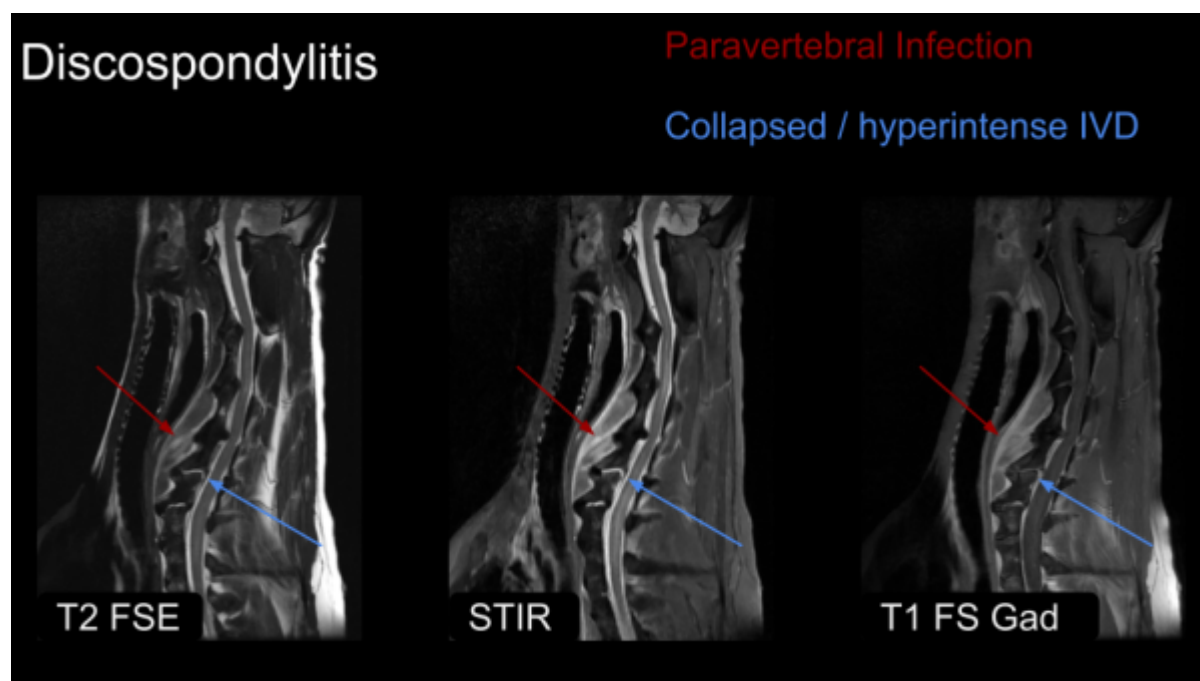

Arachnoid Diverticulum

Some notable features of arachnoid diverticulum:

- Scalpel sign

- Gliosis
- Lesion demonstrates CSF signal characteristics

Useful Sequences:

- 3D Myelogram
- 3D FIESTA-C / CISS
- Sag T2 FSE







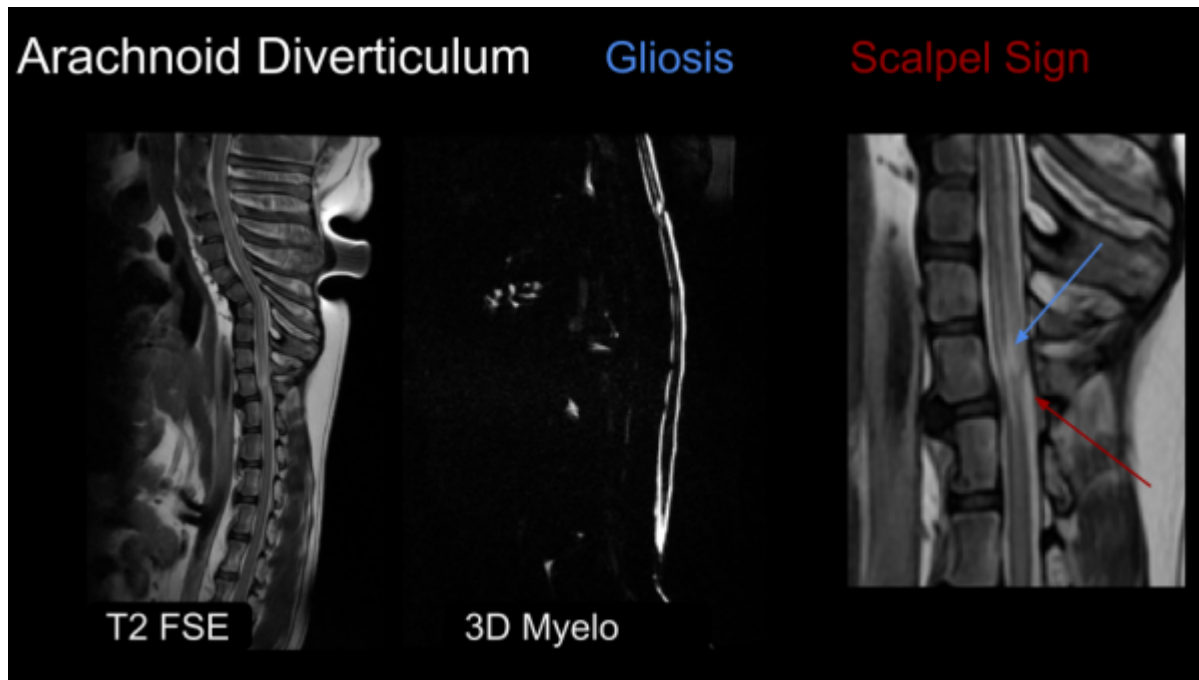

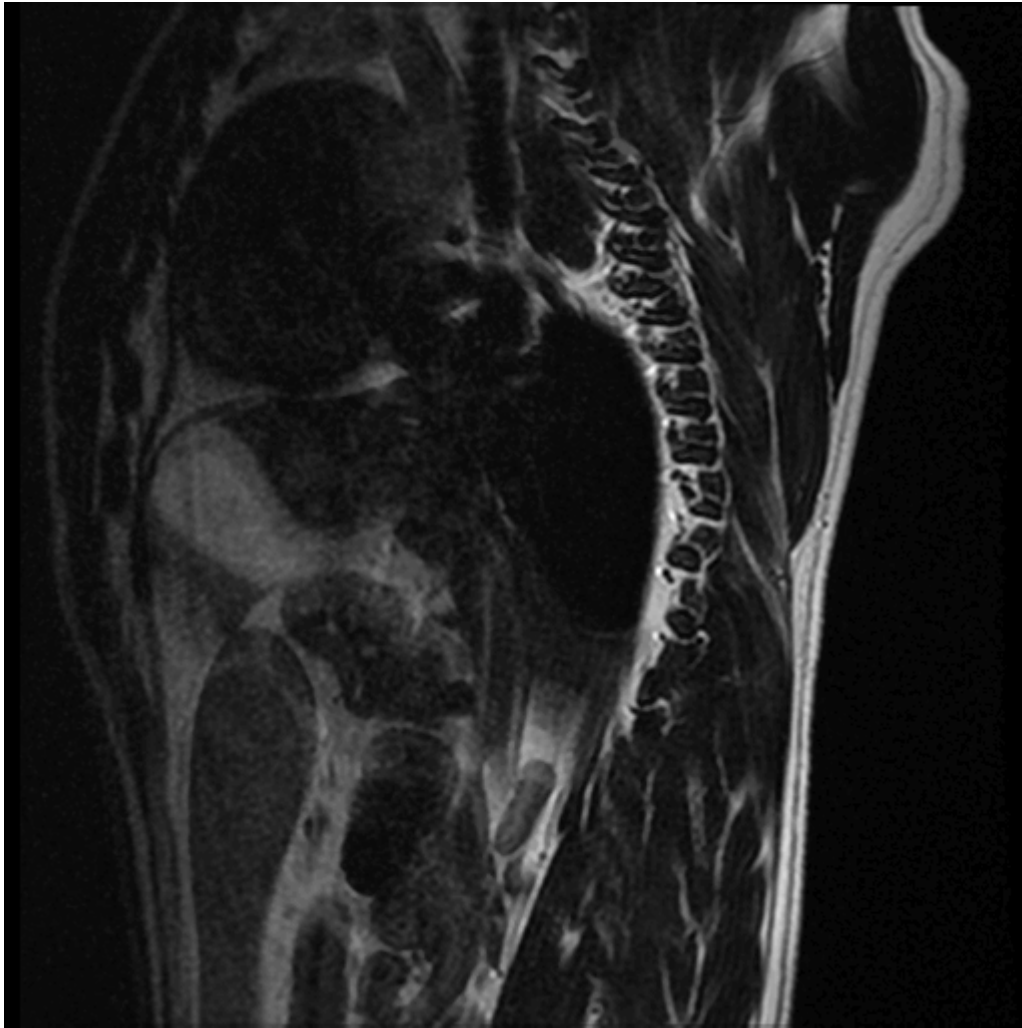

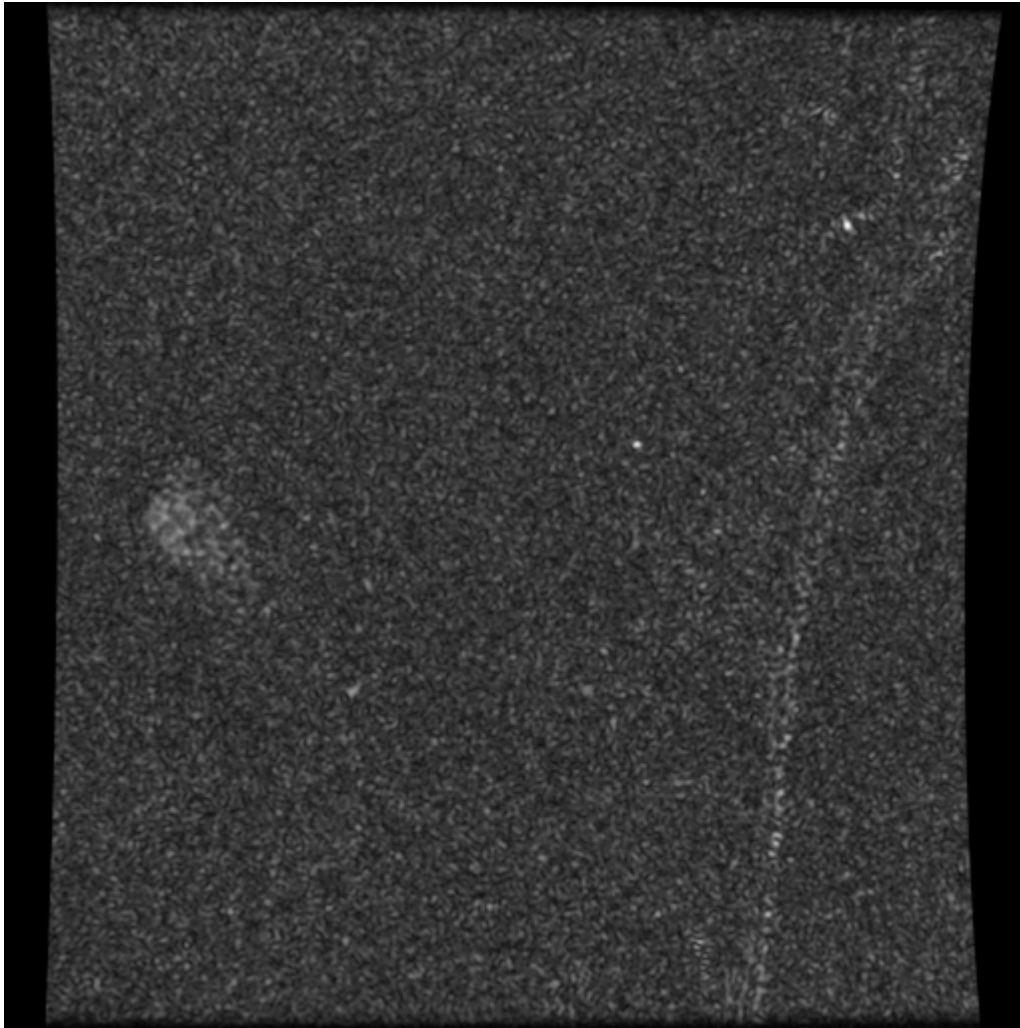

Fibrocartilaginous Embolism (FCE)

FCE is like a 'stroke' in the spinal cord; a small piece of IVD embolizes into a small spinal artery and occludes blood flow leading to ischemia or infarction in the spinal cord.

Notable Features:

- Sharply Demarcated
- Grey matter affected
- Can be linear
- Possible hemorrhage
- Swelling of the spinal cord
- Possible gad enhancement
- T2/STIR hyperintensity

Useful Sequences:

- T2 or STIR
- T1 Post Gad
- T2* if hemorrhage
- DWI if specialized sequences are available

Fibrocartilaginous Embolism (FCE)



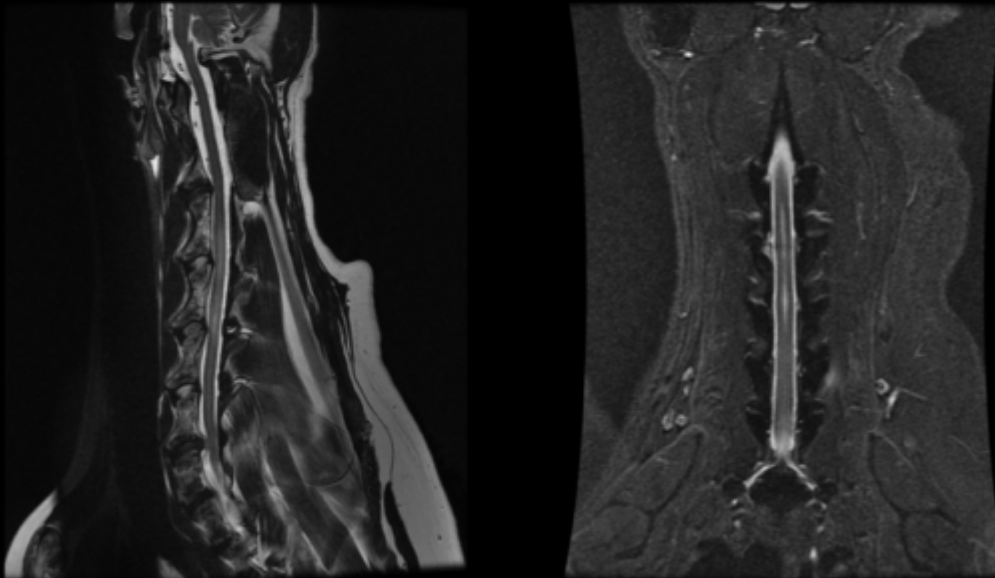

Fibrocartilaginous Embolism (FCE)



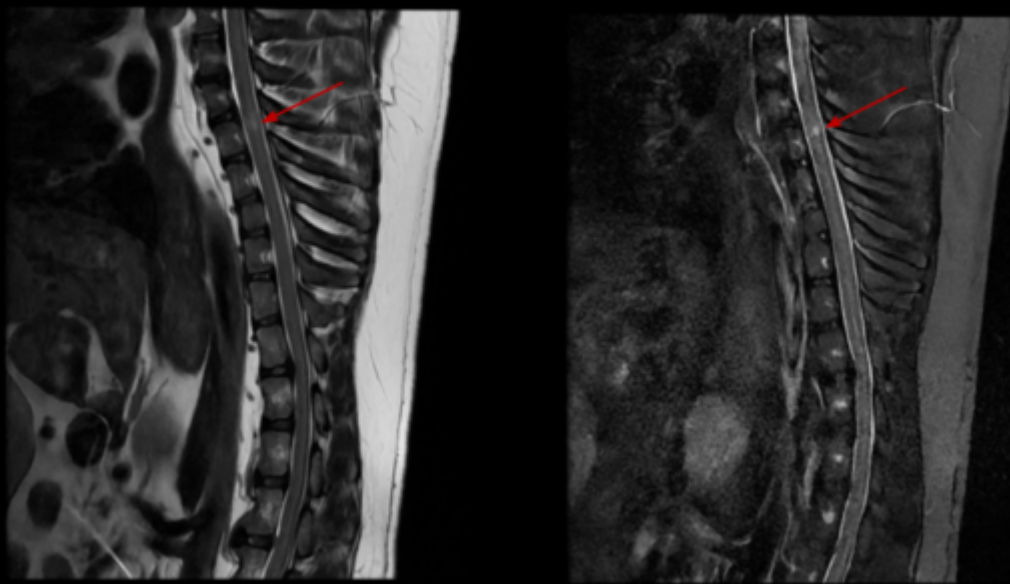

From:

<https://wiki.virtual-scan.com/> - Knowledge Portal

Permanent link:

<https://wiki.virtual-scan.com/doku.php?id=otherspinediseases&rev=1781284133>

Last update: 2026/06/12 17:08

